NARAYANI HOSPITAL



Age / Gender: 50/Female
Patient ID: 2275
Patient Name: Binda devi

Date and Time: 25th Jul 25 3:29 PM



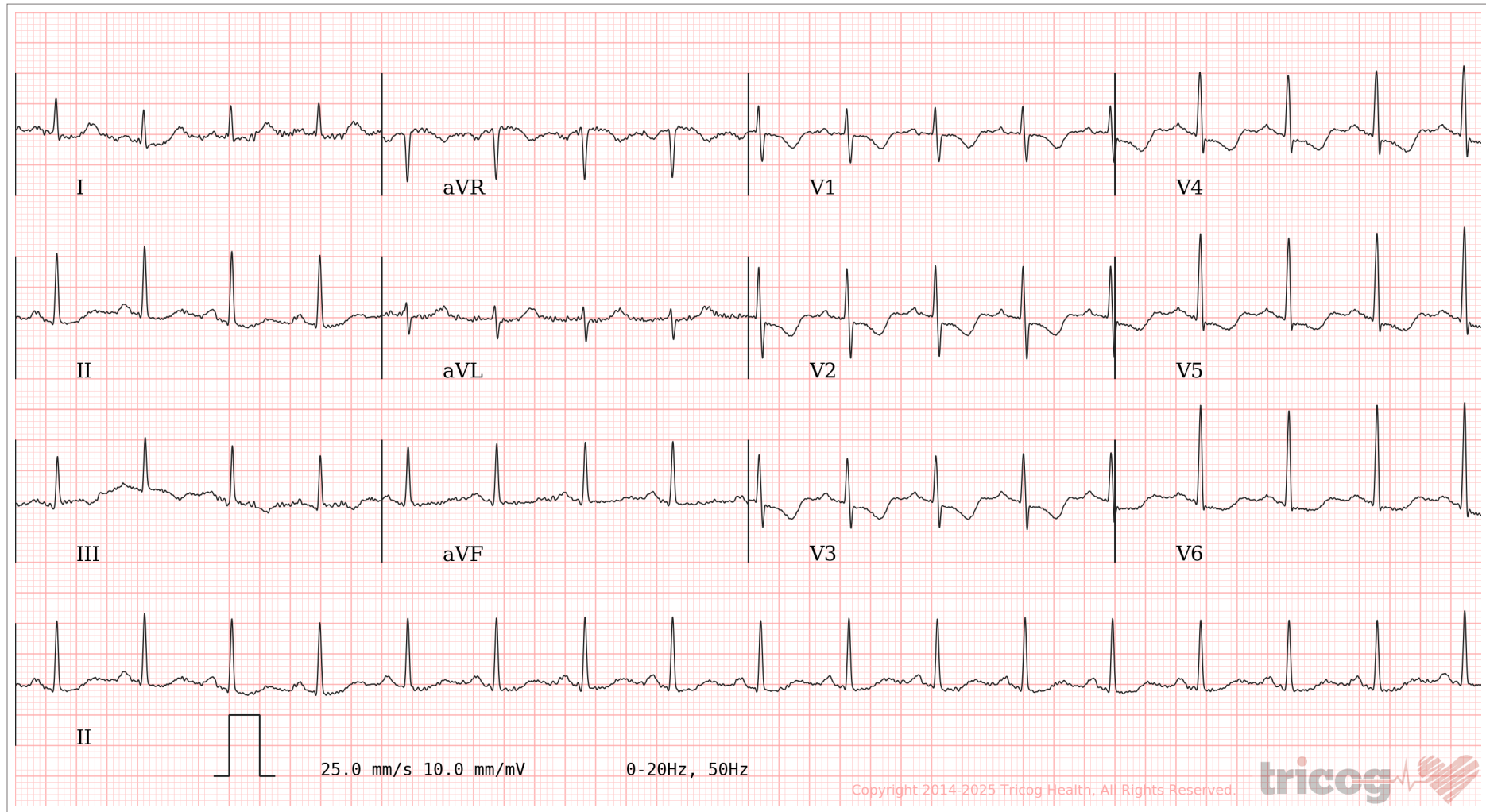

AR: 104bpm VR: 104bpm QRSD: 68ms QT: 336ms QTcB: 442ms PRI: 158ms P-R-T: 61° 69° NA

Sinus Tachycardia, Significant Anterolateral Ischemia changes seen. Please correlate clinically.

REPORTED BY

Dr. Devendra Muralidhar Dhande

Dr. Devendra Muralidhar Dhande

Disclaimer: Analysis in this report is based on ECG alone and should only be used as an adjunct to clinical history, symptoms and results of other invasive and non-invasive tests and must be interpreted by a qualified physician.